S DREMATCHEFF

M EL HAJJAM

Homme de 58 ans

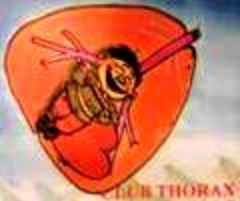

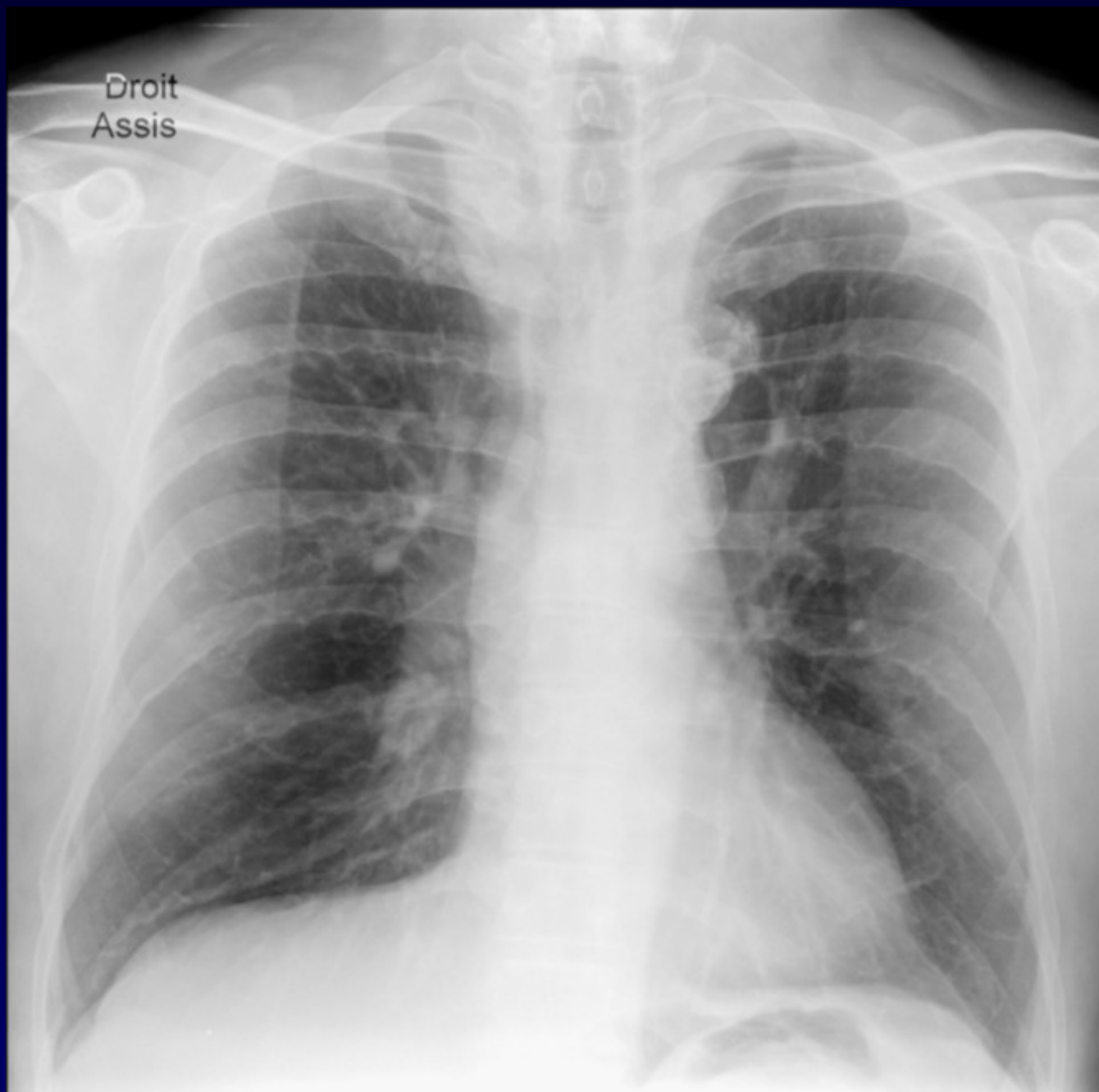

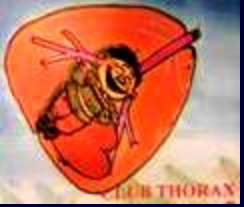

Diagnostic ?

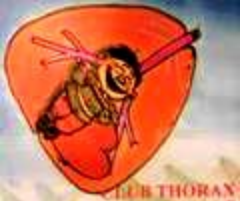

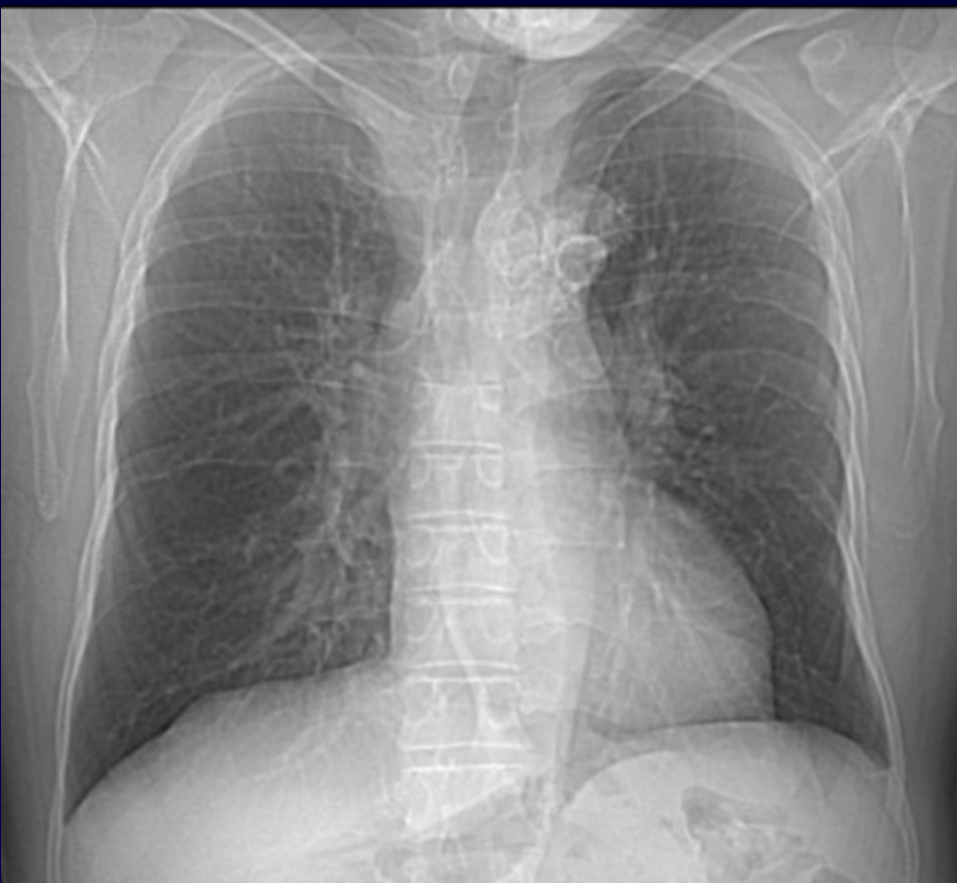

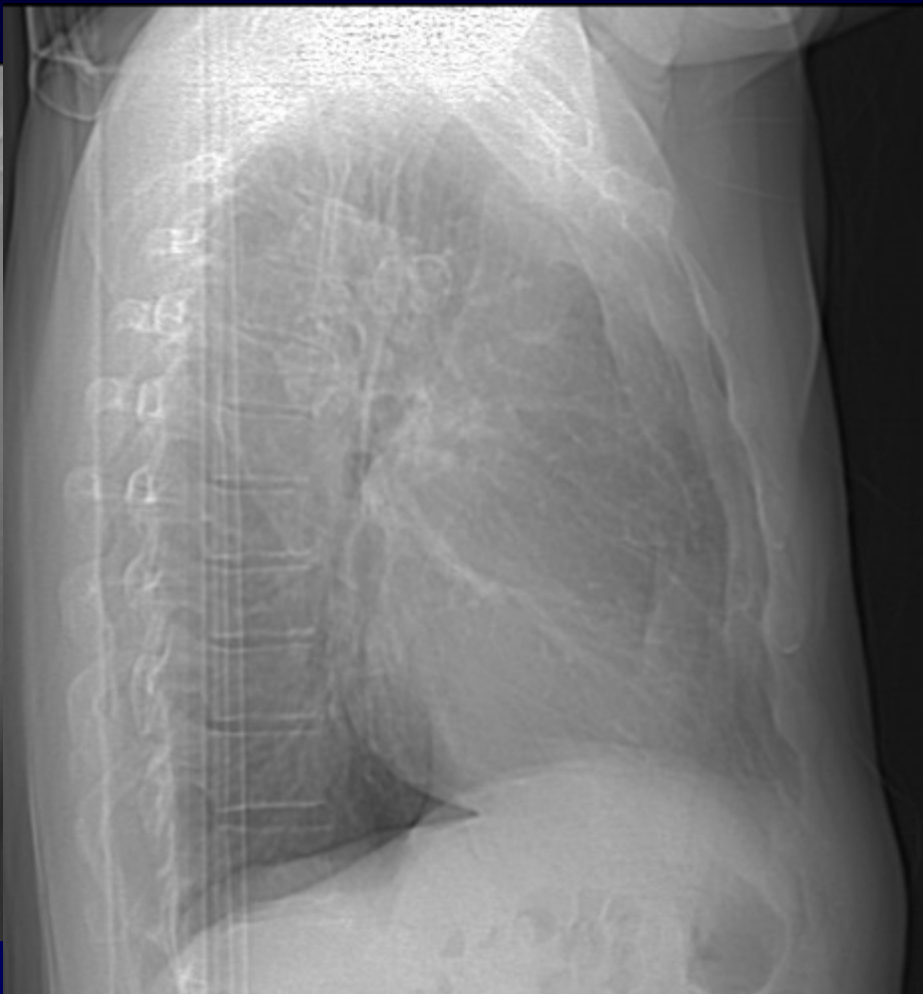

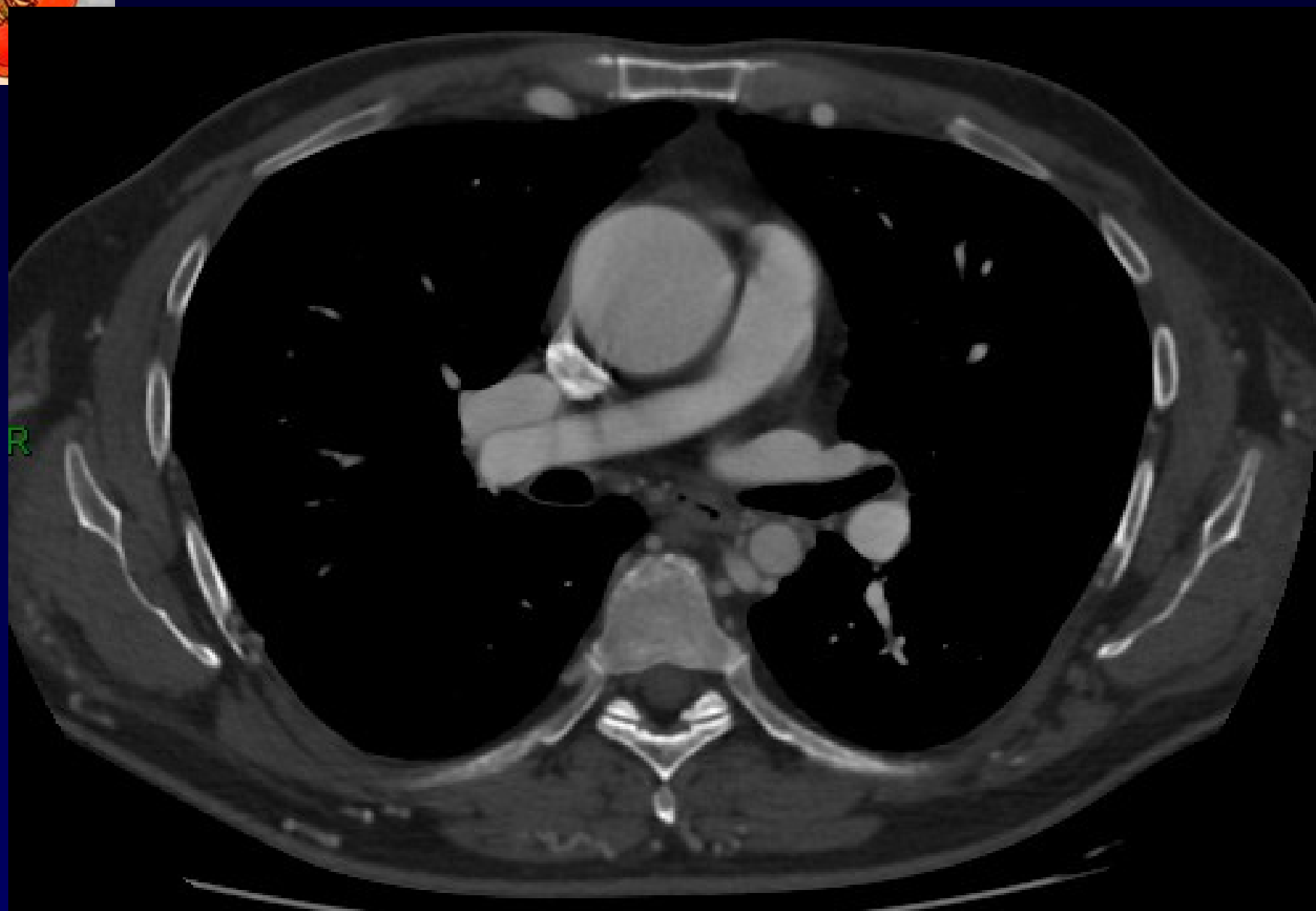

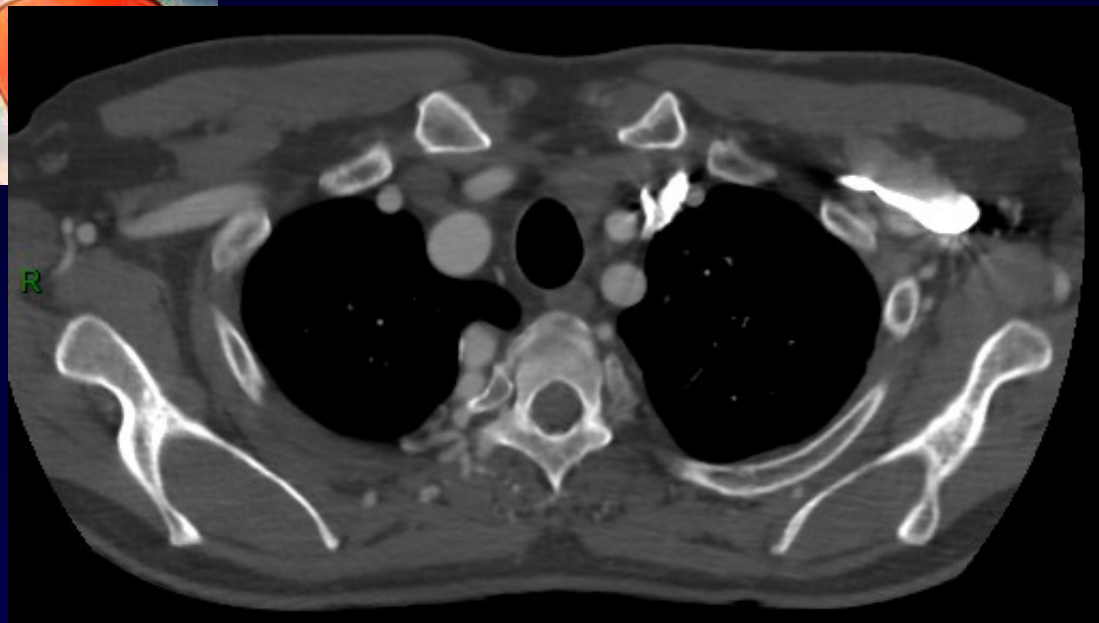

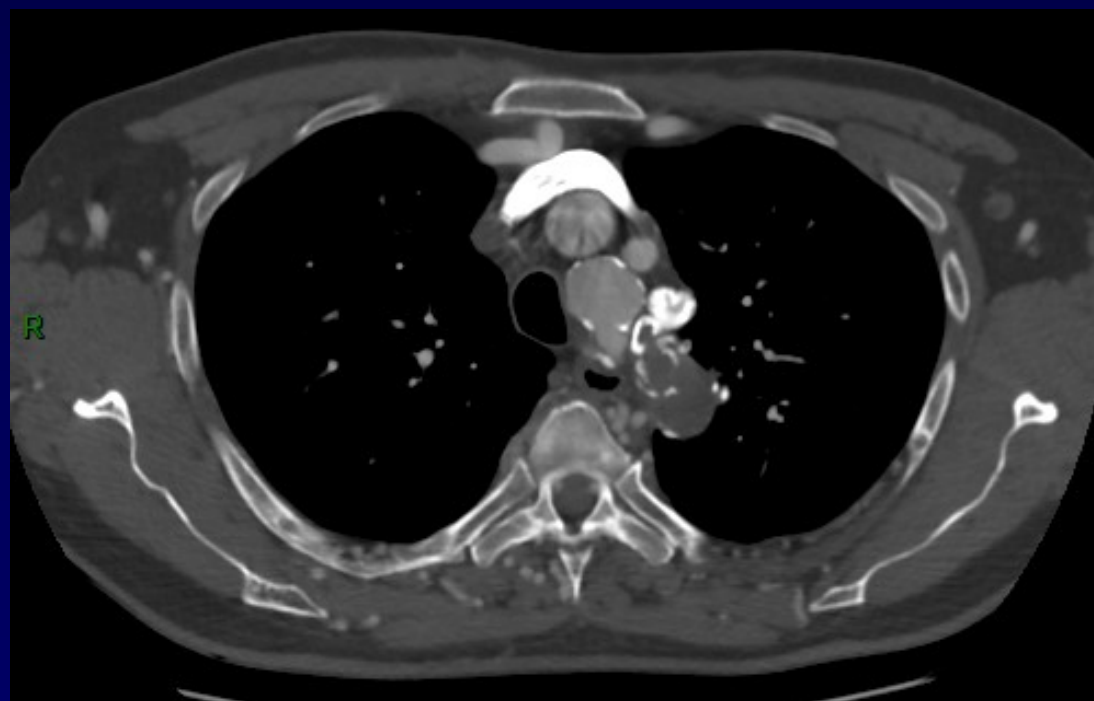

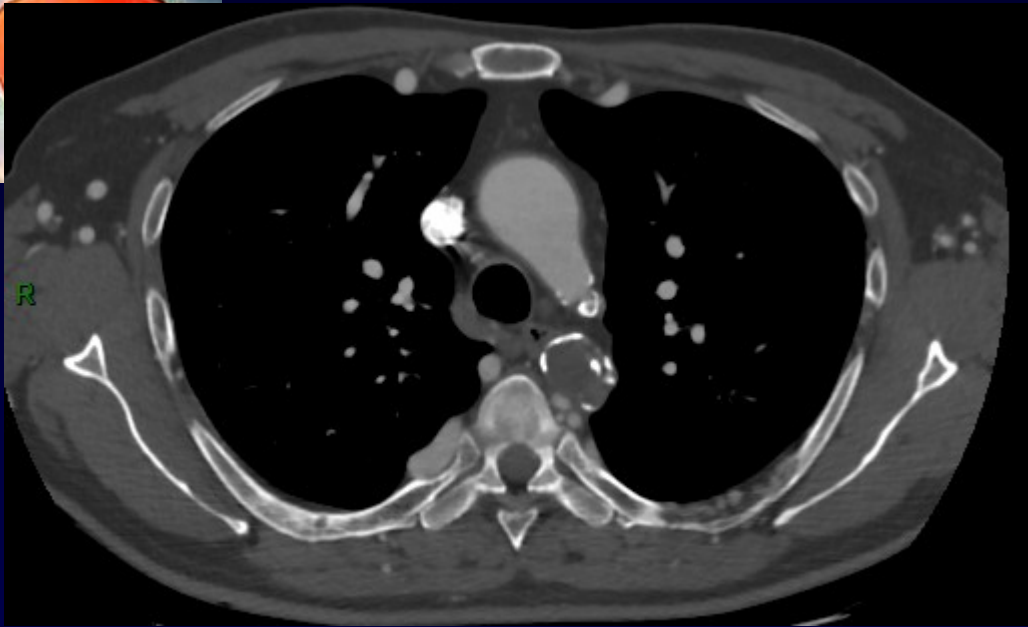

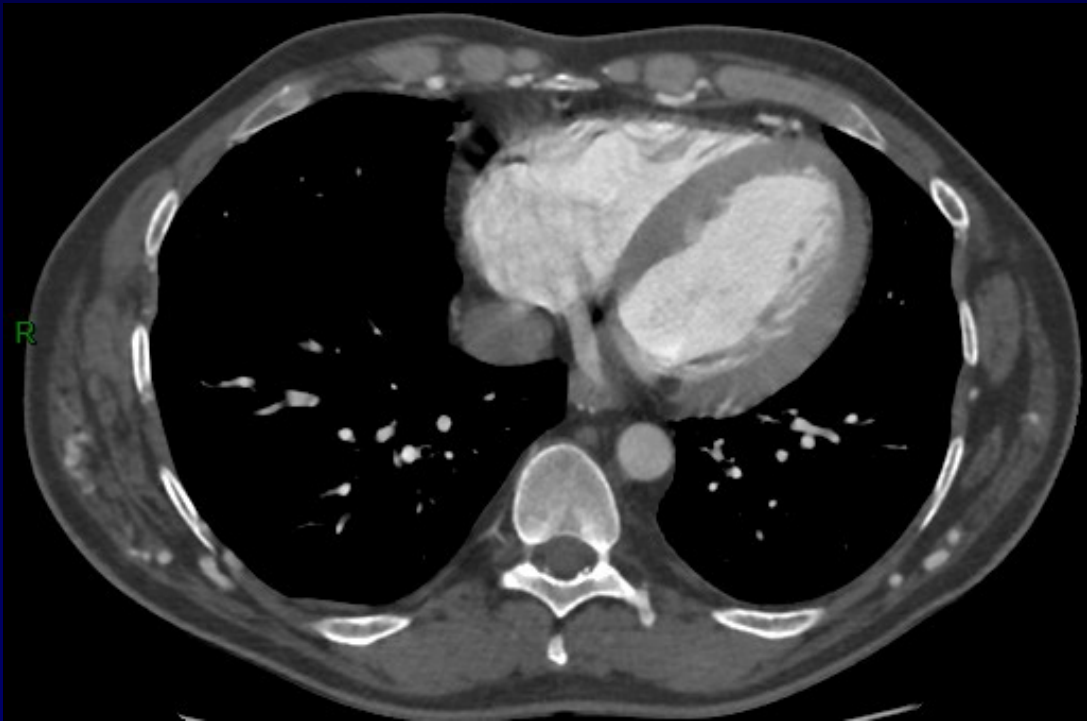

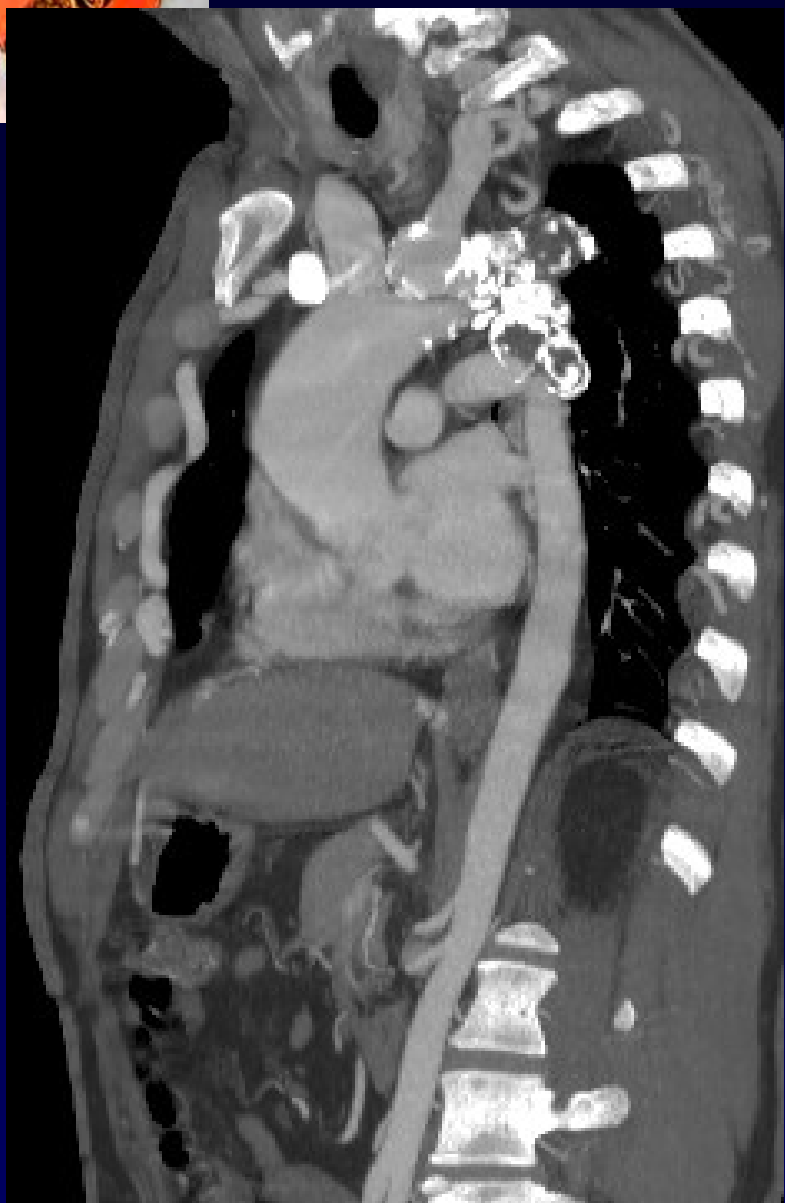

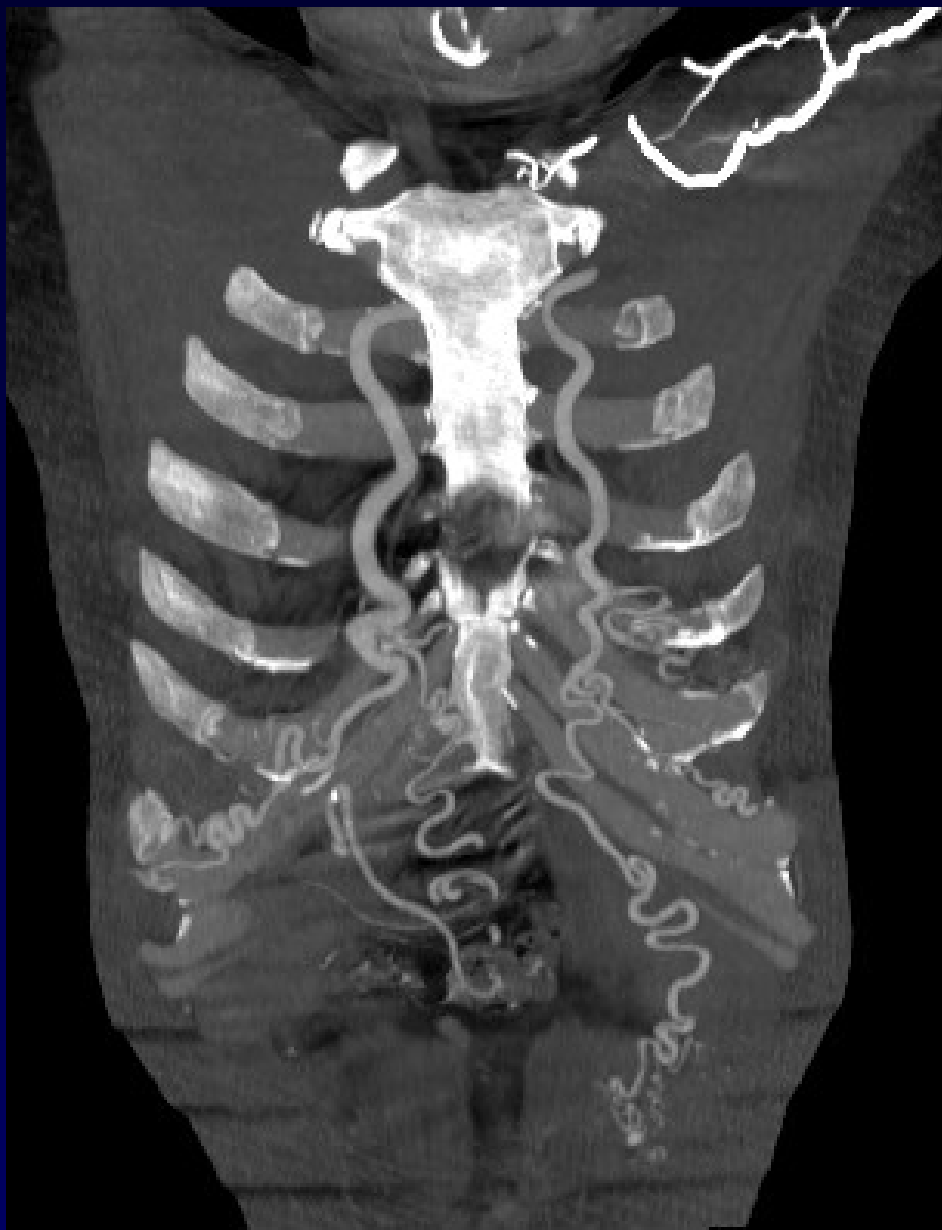

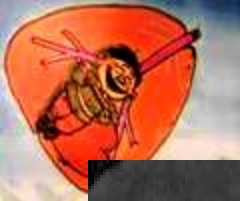

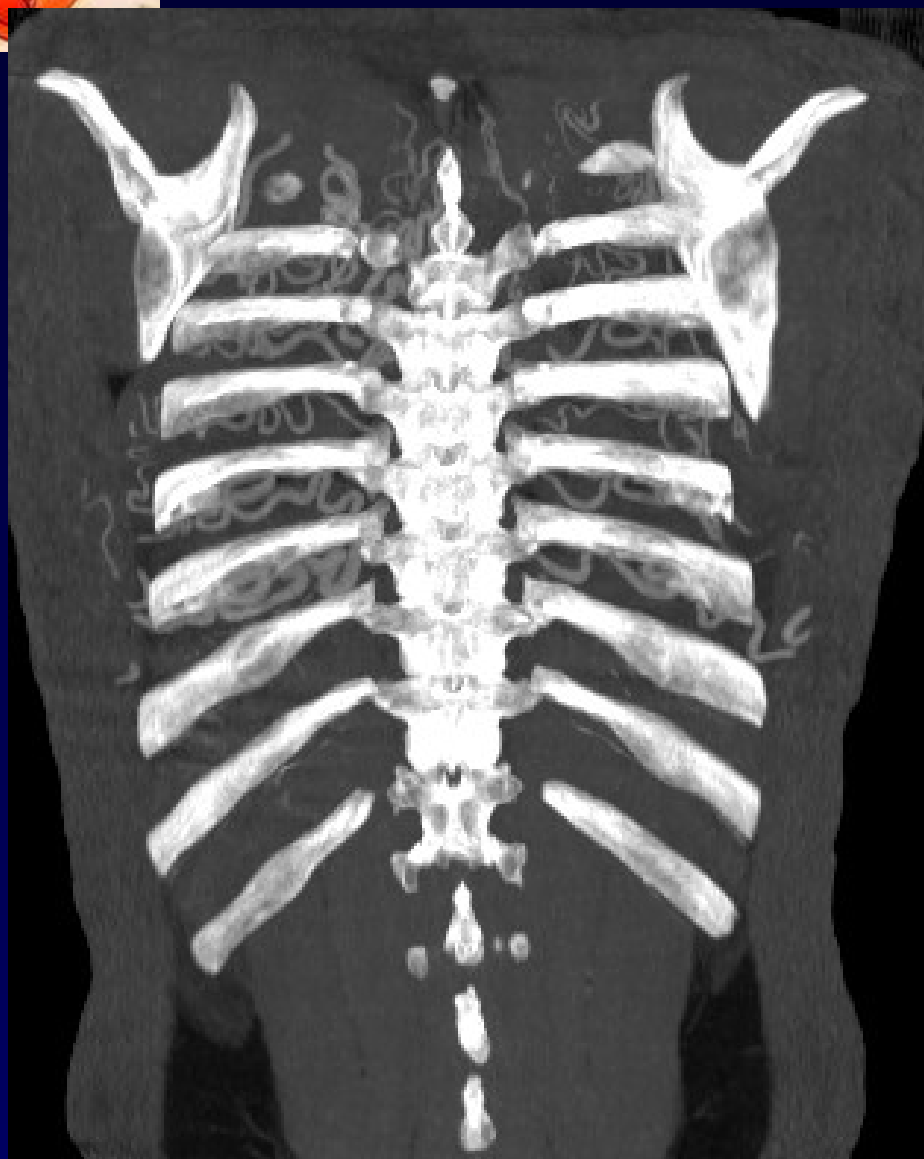

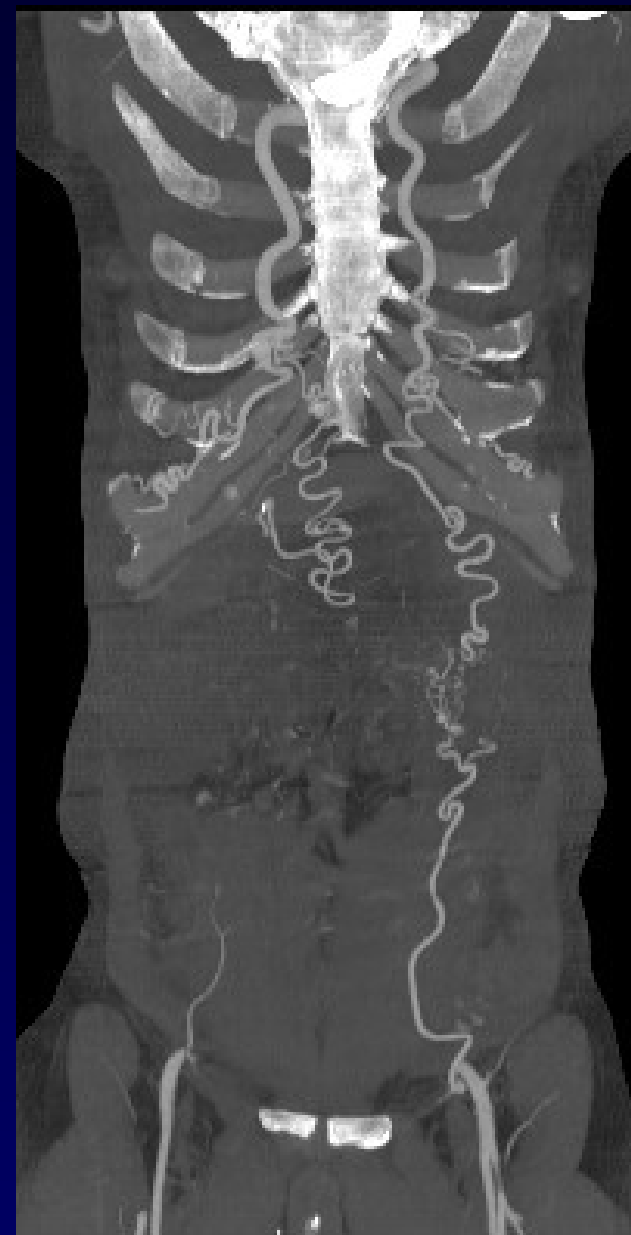

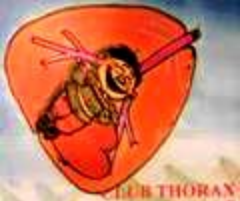

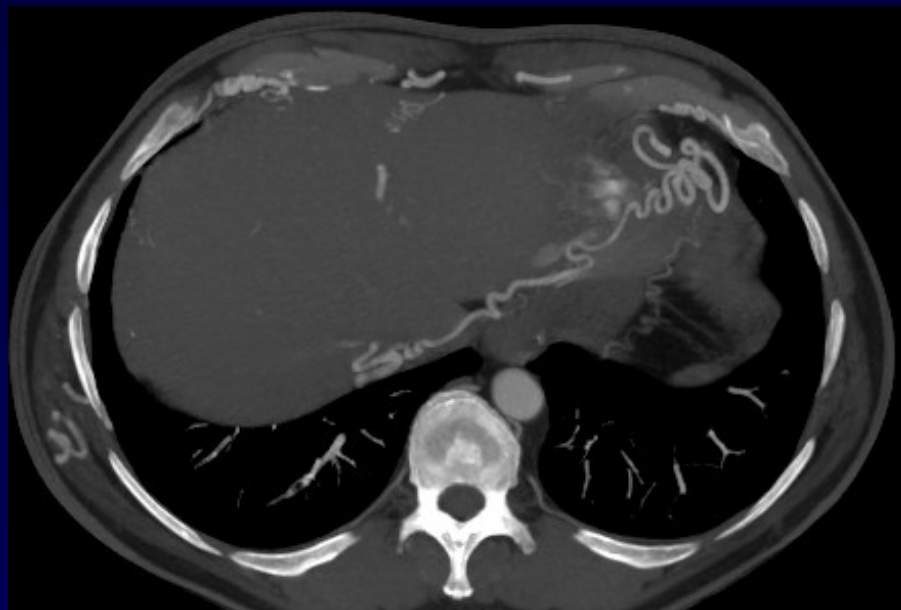

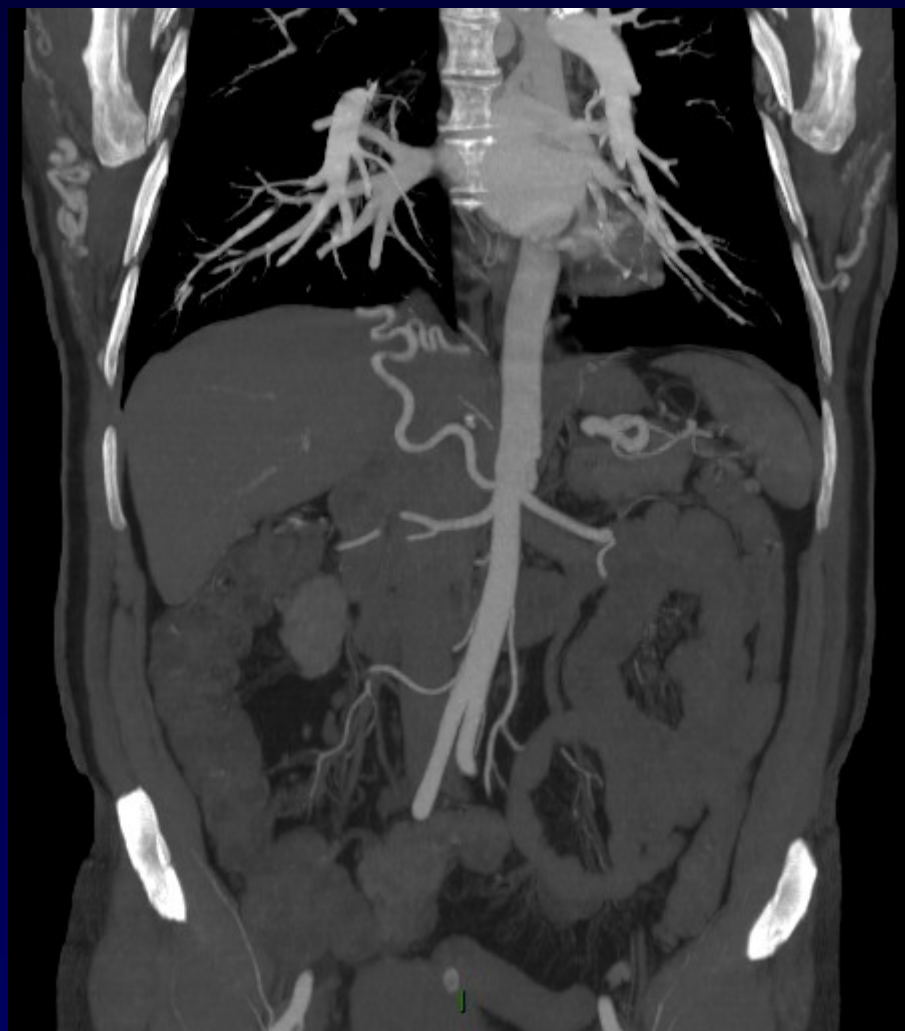

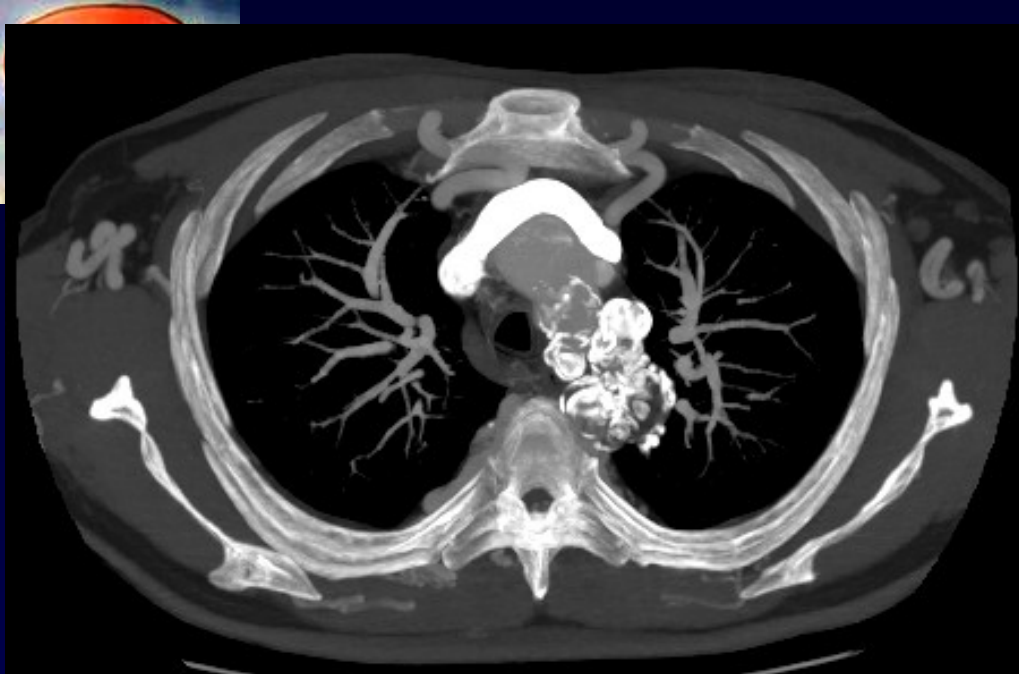

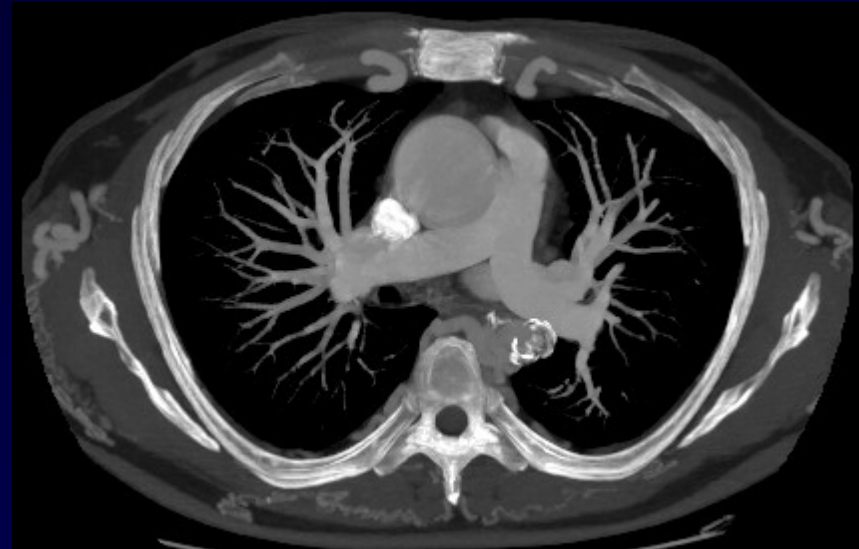

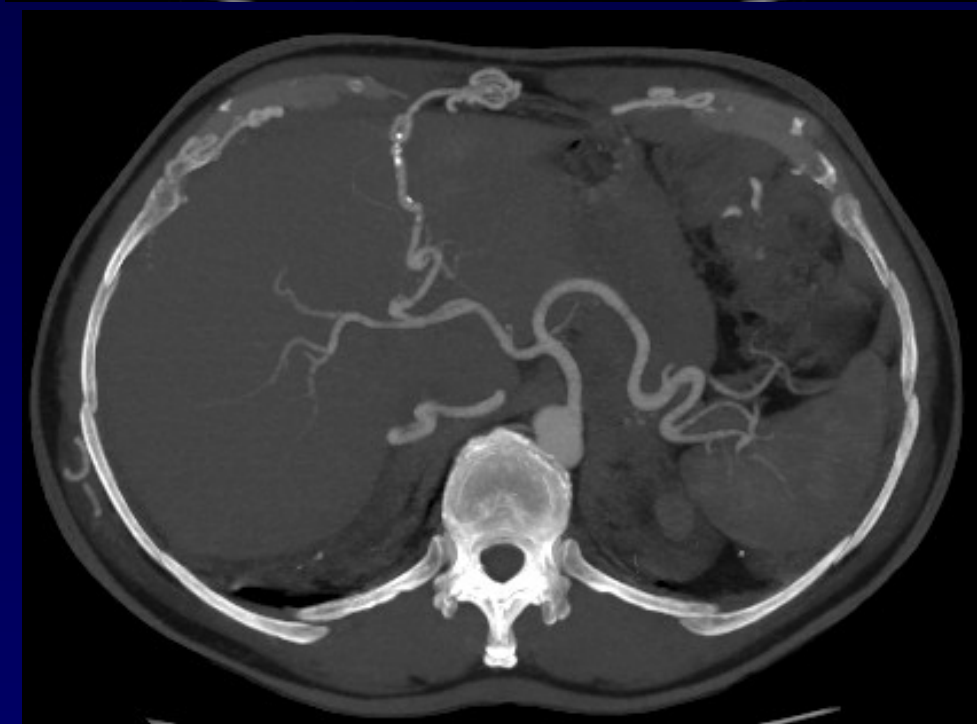

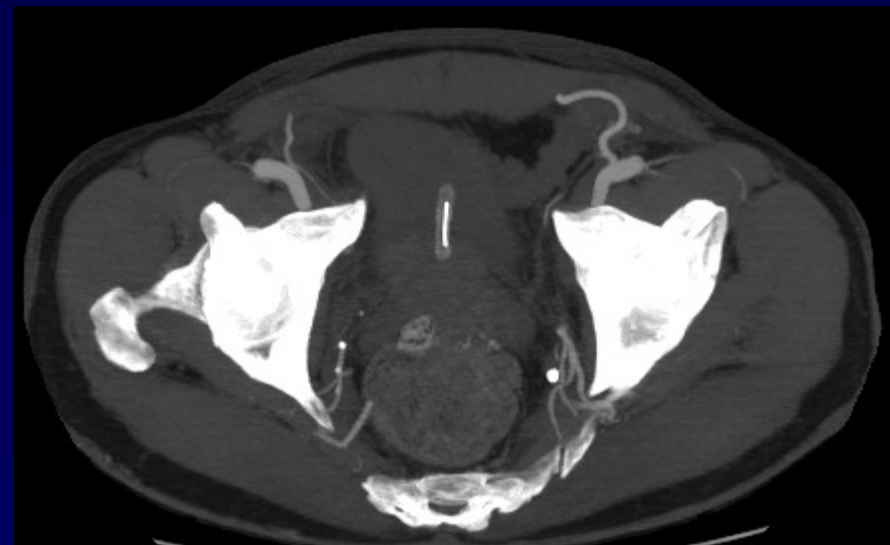

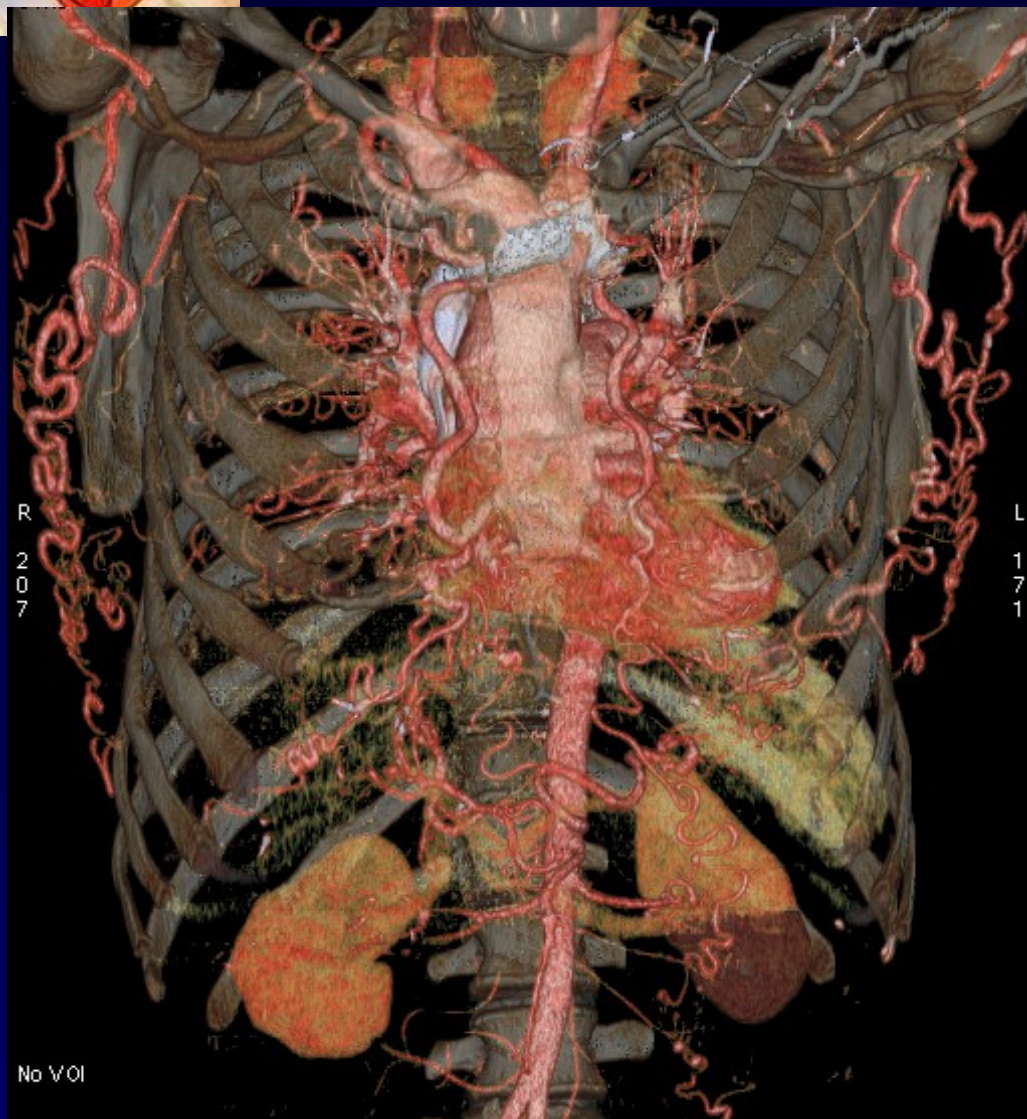

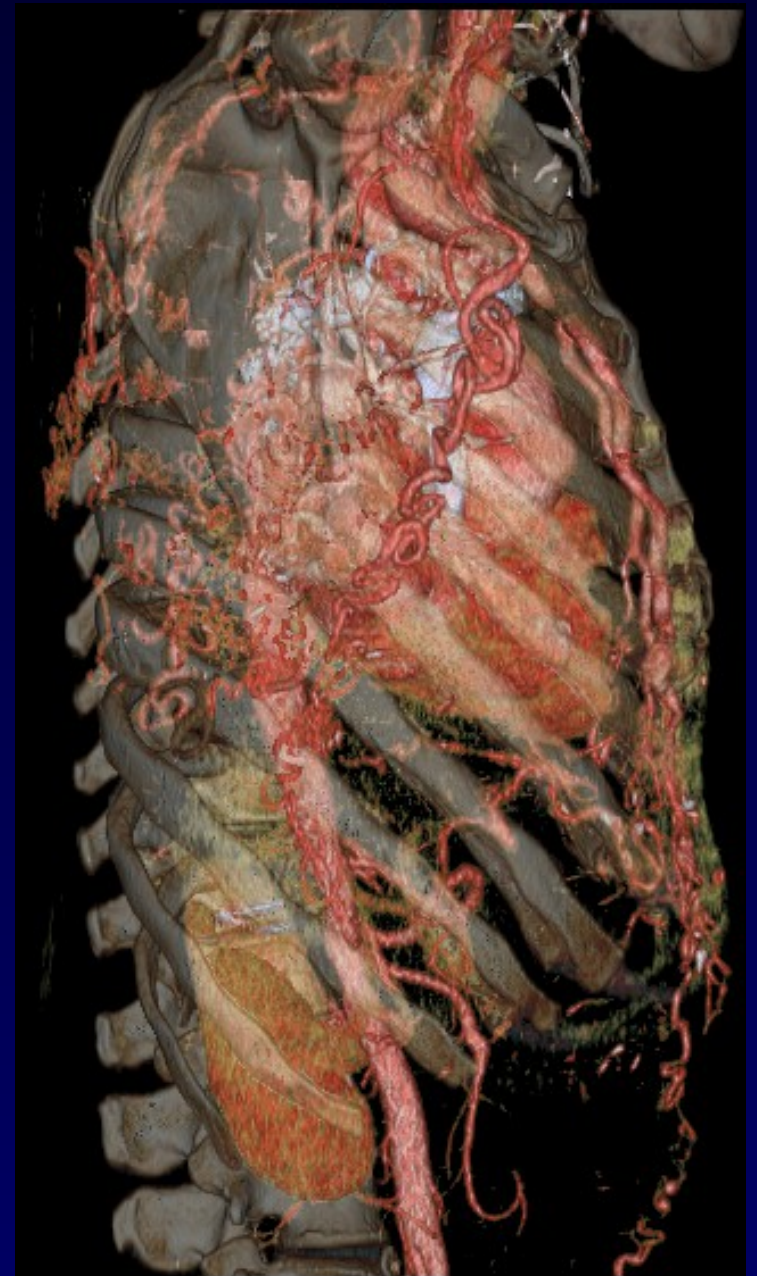

DF-OV 37.8cm
STND



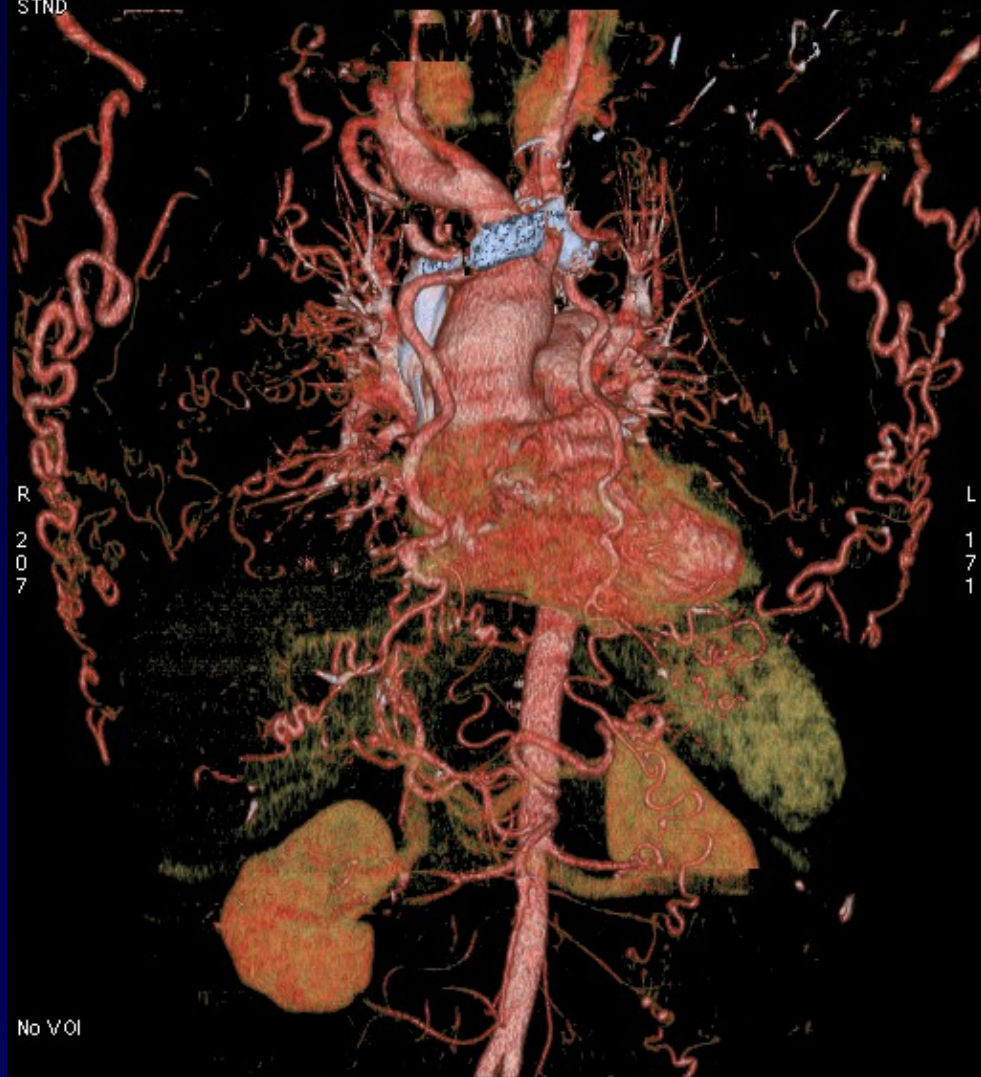

No VOI





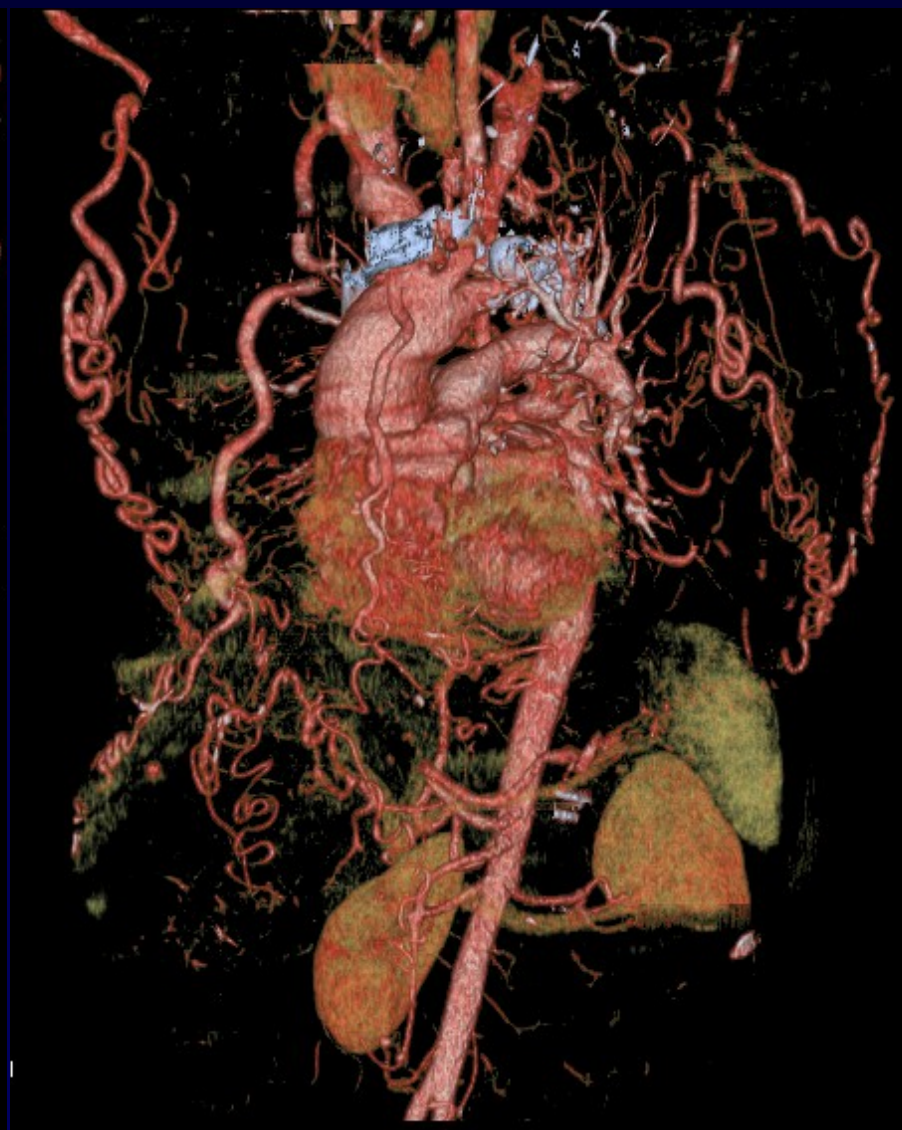

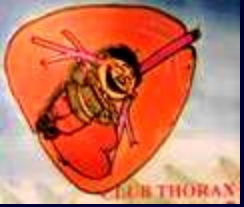

Diagnostic

Coarctation de l'aorte

